



Clinical and genetic spectrum of Birt–Hogg–Dubé syndrome patients in whom pneumothorax and/or multiple lung cysts are the presenting feature

Makiko Kunogi, Masatoshi Kurihara, Takako Shigihara Ikegami, et al.

J Med Genet 2010 47: 281-287

doi: 10.1136/jmg.2009.070565

Updated information and services can be found at:

<http://jmg.bmj.com/content/47/4/281.full.html>

These include:

References

This article cites 30 articles, 10 of which can be accessed free at:

<http://jmg.bmj.com/content/47/4/281.full.html#ref-list-1>

Open Access

This is an open-access article distributed under the terms of the Creative Commons Attribution Non-commercial License, which permits use, distribution, and reproduction in any medium, provided the original work is properly cited, the use is non commercial and is otherwise in compliance with the license. See: <http://creativecommons.org/licenses/by-nc/2.0/> and <http://creativecommons.org/licenses/by-nc/2.0/legalcode>.

Email alerting service

Receive free email alerts when new articles cite this article. Sign up in the box at the top right corner of the online article.

Notes

To order reprints of this article go to:

<http://jmg.bmj.com/cgi/reprintform>

To subscribe to *Journal of Medical Genetics* go to:

<http://jmg.bmj.com/subscriptions>

Clinical and genetic spectrum of Birt–Hogg–Dubé syndrome patients in whom pneumothorax and/or multiple lung cysts are the presenting feature

Makiko Kunogi,^{1,2} Masatoshi Kurihara,^{2,3} Takako Shigihara Ikegami,⁴ Toshiyuki Kobayashi,⁵ Noriko Shindo,⁴ Toshio Kumasaka,^{2,6} Yoko Gunji,^{1,2} Mika Kikkawa,⁴ Shin-ichiro Iwakami,⁷ Okio Hino,⁵ Kazuhisa Takahashi,¹ Kuniaki Seyama^{1,2}

► Supplementary material is published online only. To view these files please visit the journal online <http://jmg.bmj.com/content/vol47/issue4>

¹Department of Respiratory Medicine, Juntendo University School of Medicine, Bunkyo-Ku, Tokyo, Japan

²The Study Group of Pneumothorax and Cystic Lung Diseases, Setagaya-Ku, Tokyo, Japan

³Pneumothorax Center, Nissan Tamagawa Hospital, Setagaya-Ku, Tokyo, Japan

⁴Division of Molecular and Biochemical Research, Biomedical Research Center, Juntendo University Graduate School of Medicine, Bunkyo-Ku, Tokyo, Japan

⁵Department of Pathology and Oncology, Juntendo University School of Medicine, Bunkyo-Ku, Tokyo, Japan

⁶The Division of Pathology, Japanese Red Cross Medical Center, Shibuya-Ku, Tokyo, Japan

⁷Department of Respiratory Medicine, Juntendo University Shizuoka Hospital, Izunokuni-Shi, Shizuoka, Japan

Correspondence to

Kuniaki Seyama, Department of Respiratory Medicine, Juntendo University School of Medicine, 2-1-1 Hongo Bunkyo-Ku, Tokyo, Japan 113-8421; kseyama@juntendo.ac.jp

Received 25 June 2009

Revised 23 August 2009

Accepted 24 August 2009

ABSTRACT

Background Birt–Hogg–Dubé syndrome (BHDS) is an inherited autosomal genodermatosis characterised by fibrofolliculomas of the skin, renal tumours and multiple lung cysts. Genetic studies have disclosed that the clinical picture as well as responsible germline *FLCN* mutations are diverse.

Objectives BHDS may be caused by a germline deletion which cannot be detected by a conventional genetic approach. Real-time quantitative polymerase chain reaction (qPCR) may be able to identify such a mutation and thus provide us with a more accurate clinical picture of BHDS.

Methods This study analysed 36 patients with multiple lung cysts of undetermined causes. Denaturing high performance liquid chromatography (DHPLC) was applied for mutation screening. If no abnormality was detected by DHPLC, the amount of each *FLCN* exon in genome was quantified by qPCR.

Results An *FLCN* germline mutation was found in 23 (63.9%) of the 36 patients by DHPLC and direct sequencing (13 unique small nucleotide alterations which included 11 novel mutations). A large genomic deletion was identified in two of the remaining 13 patients by qPCR (one patient with exon 14 deletion and one patient with a deletion encompassing exons 9 to 14). Mutations including genomic deletions were most frequently identified in the 3'-end of the *FLCN* gene including exons 12 and 13 (13/25=52.0%). The BHDS patients whose multiple cysts prompted the diagnosis in this study showed a very low incidence of skin and renal involvement.

Conclusions BHDS is due to large deletions as well as small nucleotide alterations. Racial differences may occur between Japanese and patients of European descent in terms of *FLCN* mutations and clinical manifestations.

INTRODUCTION

Birt–Hogg–Dubé syndrome (BHDS) is a rare, autosomal dominant inheritance genodermatosis characterised by multiple, asymptomatic, dome shaped skin papules involving the head, neck, chest, back, and arms.¹ These skin manifestations are pathologically characterised as fibrofolliculomas, or hamartomas of the hair follicles.^{1,2} BHDS is associated with hereditary renal tumours, especially hybrid oncocytic renal tumours and chromophobe renal cell carcinoma, as well as with pneumothoraces and/or multiple lung

cysts.^{3–5} A risk assessment study of BHD affected patients concluded that a diagnosis of BHDS conferred a 6.9-fold increased risk of developing renal neoplasia and a 50.3-fold increased risk of spontaneous pneumothorax.⁶ The folliculin gene (*FLCN*), also known as *BHD*, that lies within the chromosomal band 17p11.2 is mutated in patients with BHDS.⁷ The *FLCN* gene consists of 14 exons⁷ and is considered to be a tumour suppressor gene.⁸

Genetic testing, however, has disclosed that patients with BHDS show a clinical heterogeneity and do not always have the three characteristic phenotypes (involvement of skin, kidney, and lung). An isolated familial spontaneous pneumothorax without skin and renal involvements is caused by *FLCN* germline mutations.^{9–11} Among the three manifestations, lung involvement may be the earliest since spontaneous pneumothorax was reported to occur at 7 years of age in a patient with BHDS.¹²

This study extended our previous study¹⁰ and analysed the *FLCN* gene in patients with multiple cysts and/or spontaneous pneumothorax due to undetermined causes. A real-time quantitative polymerase chain reaction (qPCR) system was established for genetic testing of the *FLCN* gene since some patients with BHDS may have a large genomic deletion like other hereditary genetic disorders.^{13–16} The results demonstrated, for the first time, that not only a small nucleotide alteration, but also a genome deletion, causes BHDS and its clinical phenotype can be solely or mainly expressed in the lungs.

SUBJECTS AND METHODS

Study population

This study was approved by the ethics committees of Juntendo University. All patients who participated in this study provided their written informed consent. As previously reported, this was an extended study¹⁰ to analyse the *FLCN* gene in patients who had multiple lung cysts of undetermined causes with or without pneumothorax episodes. This study assessed 36 patients including 14 males and 22 females (the age at the first pneumothorax and the enrolment, 35.1 ± 15.3 and 48.1 ± 15.0 years old, respectively, mean \pm SD). Nine of 36 patients were smokers. They were enrolled for this study since multiple lung cysts were demonstrated by chest computed tomography (CT) when

This paper is freely available online under the BMJ Journals unlocked scheme, see <http://www.bmj.com> Error check web site

Mutation report

they had a pneumothorax or were noted to have an abnormality on their chest x-rays during a regular health check-up (for details see supplementary file).

Mutation analysis of the *FLCN* gene

Mutations of the *FLCN* gene were first screened by denaturing high performance liquid chromatography (DHPLC) followed by the direct sequencing of the *FLCN* exon which was suspected to have a mutation.¹⁰ If sequence alterations were located in the region of the splice signal sequence and supposed to affect mRNA splicing, reverse transcription of *FLCN* mRNA followed by PCR (RT-PCR) was performed using ThermoScript RT-PCR system (Invitrogen, Carlsbad, California, USA).¹⁰ The primers used for RT-PCR are listed in supplementary table 1.

If no abnormality was detected by DHPLC, then the copy number of each exon of the *FLCN* gene in the genome was quantified using real-time qPCR to detect a large genomic deletion in the *FLCN* gene. The DNA copy number of 14 exons of the *FLCN* gene (exons 1 to 14) was determined with an iCycler real-time PCR detection system (Applied Biosystems, Foster City, California, USA) using the DNA binding dye SYBR Green I. If qPCR indicated a germline deletion in the *FLCN* gene, Southern blotting was performed to confirm the qPCR result (see supplementary file and supplementary table 1 listing the primers for qPCR).

Nucleotide alterations were described relative to a reference sequence of coding DNA according to the nomenclature recommended by den Dunnen and Antonarakis¹⁷: the nucleotide +1 in the coding DNA sequence of *FLCN* is the A of the ATG translation initiation codon.

RESULTS

Germline mutation of the *FLCN* gene

An *FLCN* germline mutation was found in 23 (63.9%) of the 36 patients by DHPLC. The remaining 13 patients were examined

by qPCR, and a genomic deletion was found in two patients (15.4%). Accordingly, an *FLCN* germline mutation was found in 25 (69.4%) of the 36 patients with multiple lung cysts (table 1).

DHPLC screening resulted in the identification of 13 unique mutations including three nonsense mutations, four deletions, two insertions, one composite mutation consisting of insertion and deletion, and three splice acceptor site mutations. No missense mutation was identified in the study population. Eleven of them were novel (supplementary figures 1 and 2). Five mutations including two splice acceptor site mutations were expected to cause abnormalities in *FLCN* mRNA splicing. The effect of a mutation on *FLCN* mRNA transcripts was examined using Epstein–Barr virus lymphoblastoid B cell line (EBV-LCL) established from the patient using RT-PCR,¹⁰ which confirmed that all five mutations generated the exon skipped transcript together with normally spliced transcript (supplementary figure 2). Most of the mutations identified in this study were expected to cause a frameshift leading to the premature protein truncation, but c.769–771delTCC and three of five mutations within the region of the splice signal sequence (supplementary figures 2A–C) were expected to cause in-frame amino acid deletions (table 1).

A large genomic deletion in the *FLCN* gene was identified in two patients, c.872–?_c.1740+?del and c.1539–?_c.1740+?del, using qPCR (figure 1). Patient JBR14 showed a decreased haploid copy number close to 0.5 in exons 9 to 14, suggesting a large genomic deletion spanning from exons 9 to 14. On the other hand, JBR18 showed a decreased haploid copy number close to 0.5 only in exon 14, suggesting a genomic deletion including exon 14 and 3'-untranslated region. These findings were confirmed with a conventional Southern blotting analysis (figure 2). *Bam*HI digestion of normal controls generated a single positive fragment (figure 2A; 13917 bp in size as expected in figure 2B) since other fragments are expected not to show up due to their small sizes. In patients JBR18 and JBR14, a smaller fragment, (a) and (b) in figure 2A, respectively, were

Table 1 The results of mutation analysis of the *FLCN* gene

Patient	Location	Mutation	Predicted results
JBR4	Exon 10	c.1063-10_1065delTCTGTTTAGGTC	Exon 10 skip (38 amino acid in-frame deletion)
JBR7	Exon 10	c.1063-10_1065delTCTGTTTAGGTC	Exon 10 skip (38 amino acid in-frame deletion)
JBR8	Exon 13	c.1533G→A (W511X)	Protein truncation
JBR9	Exon 12	c.1347_1353dupCCACCCT	Frame shift, protein truncation
JBR10	Exon 7	c.769_771delTCC	In-frame deletion
JBR11	Exon 9	c.887C→A (S296X)	Protein truncation
JBR12	Exon 13	c.1533_1536delGATG	Frame shift, protein truncation
JBR13	Exon 13	c.1433-1G→T	Exon 13 skip (frame shift, protein truncation)
JBR14	Exon 9 ~ 14	c.872-?_c.1740+?del	Protein truncation
JBR15	Exon 12	c.1347_1353dupCCACCCT	Frame shift, protein truncation
JBR16	Exon 12	c.1347_1353dupCCACCCT	Frame shift, protein truncation
JBR17	Exon 10	c.1063-2A→G	Exon 10 skip (38 amino acid in-frame deletion)
JBR18	Exon 14 ~	c.1539-?_c.1740+?del	Protein truncation
JBR19	Exon 6	c.[564_565dupCC;566_577delTGCTGGGAAGG]	Frame shift, protein truncation
JBR20	Exon 5	c.328C→T (Q110X)	Protein truncation
JBR21	Exon 12	c.1347_1353dupCCACCCT	Frame shift, protein truncation
JBR22	Exon 12	c.1347_1353dupCCACCCT	Frame shift, protein truncation
JBR23	Exon 6	c.397-7_399delCCTCCAGGTC	Exon 6 skip (74 amino acid in-frame deletion)
JBR24	Exon 13	c.1533_1536delGATG	Frame shift, protein truncation
JBR25	Exon 12	c.1347_1353dupCCACCCT	Frame shift, protein truncation
JBR26	Exon 12	c.1347_1353dupCCACCCT	Frame shift, protein truncation
JBR27	Exon 12	c.1347_1353dupCCACCCT	Frame shift, protein truncation
JBR28	Exon 9	c.997_998dupTC	Frame shift, protein truncation
JBR29	Exon 11	c.1177-5_1177-3delCTC	Exon 11 skip (frame shift, protein truncation)
JBR30	Exon 7	c.769-771delTCC	In-frame deletion

Figure 1 Analysis of the *FLCN* haploid copy number. *FLCN* copy number status (mean \pm SD) was determined by quantitative polymerase chain reaction (qPCR). The representative data from exon 8 to exon 14 of the *FLCN* gene, and the data of two reference genes, *ZNF80* and *GPR15*, in two patients (JBR14 and JBR18) and normal genomic DNA (calibrator) are presented. JBR14 showed the gene dosage value close to 0.5 in 6 exons (exons 9 to 14), suggesting a large genomic deletion encompassing from exon 9 to exon 14. On the other hand, JBR18 showed the gene dosage value close to 0.5 only in exon 14, suggesting a genomic deletion of exon 14 and 3'-untranslated region. The gene dosage values of the remaining exons (exons 1 to 7) for JBR14 and JBR18 were close to 1.0 (data not shown).



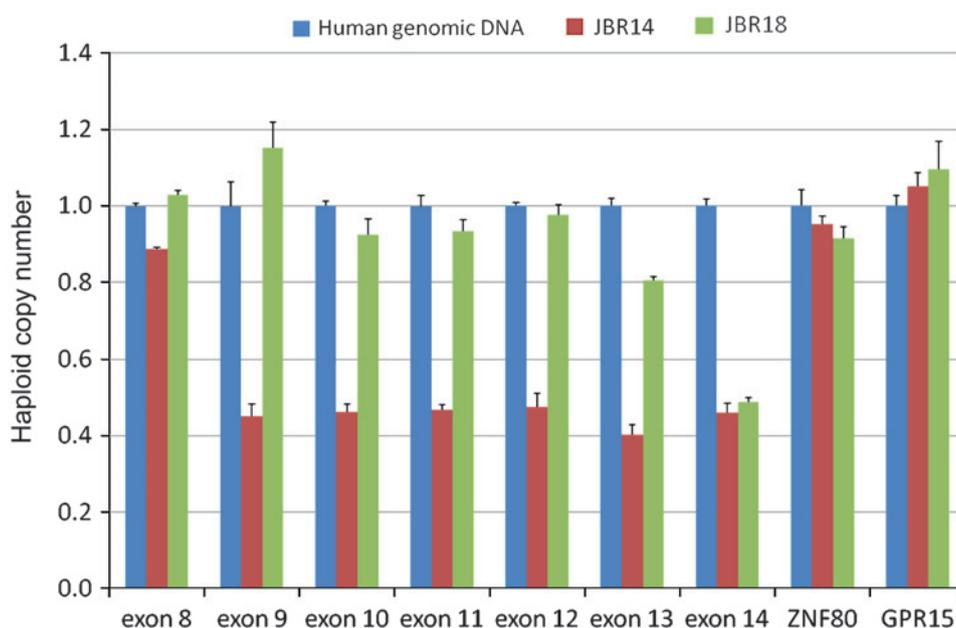

demonstrated together with the fragment found in normal controls. *EcoRI* digestion yielded three fragments that were recognised in normal controls (figure 2A), two large fragments (10 609 bp and (c) as expected in figure 2B) and a smaller fragment (5988 bp as expected in figure 2B). In contrast, an aberrant fragment was identified (d) in patient JBR18 and (e) in JBR14, together with three fragments found in normal controls (figure 2A). The identical pattern of DNA fragments was confirmed in 10 normal controls when digested with *BamHI* and *EcoRI*.

Clinical features of the BHDS patients in whom pneumothorax and/or multiple lung cysts are the presenting feature

The clinical features of 25 patients who were shown to carry an *FLCN* germline mutation in this study are summarised in table 2. In addition, to delineate the clinical features of patients with BHDS more precisely, five previously reported patients were included.¹⁰ Accordingly, 30 patients with BHDS included six males and 24 females. *FLCN* mutations were more frequently identified in females although BHDS is believed to have no gender predilection. This seems to be a selection bias since our hospital is the main institution in Japan where patients with suspected or diagnosed lymphangioliomyomatosis are most often referred to. The age at enrolment to the study was 45.7 ± 15.4 years old (mean \pm SD). All but one patient (29/30, 96.7%) had pneumothorax. Patient JBR19 had no information on the side that experienced pneumothorax and then 20 of 28 (71.4%) experienced pneumothorax in both lungs. The majority of patients (25 of 29; 86.2%) had pneumothorax repeatedly by the time of their enrolment. Only one patient had no episode of pneumothorax, but had multiple lung cysts. Only four patients experienced one pneumothorax. The total median number of pneumothorax episodes was three (range 0–8). No tendency for the side of pneumothorax episodes was recognised. The most frequent combination of phenotypes in the current group was lung cysts without skin lesions and renal disease, and this was demonstrated in 21 patients (70.0%). The median age of the 21 patients whose manifestation was only multiple lung cysts was 38 years old (range 23–85 years). All patients were screened for skin lesion by dermatologists. Skin lesions were detected in seven patients and only two patients had a histological

confirmation: JBR16 (fibrofolliculomas) and JBR30 (seborrhoeic keratosis). All patients were screened for renal tumour by utilising either ultrasonography or CT. Renal tumours were very rare in this group and were found in only two patients, JBR15 with a single angiomyolipoma in the right kidney and JBR19 with a renal cancer (histopathological information was unavailable). Three patients had carcinoma in a different organ, including the breast, thyroid, and colon in their medical history.

Spectrum of germline *FLCN* mutations

FLCN mutations identified in 30 Japanese patients whose presenting feature is pneumothorax and/or multiple lung cysts are summarised and the features were compared with those reported by the National Cancer Institute (NCI) group (figure 3).^{19 20} There were 18 unique mutations including two genomic deletions in the current study population, while the NCI group found 36 unique mutations. Deletion and insertion were the mutation type that was most frequently detected in both groups. The missense mutation, c.1523A>G (K508R), was detected in the NCI group, but not in the current study population. The mutations were distributed over the entire region in both groups. However, the mutation seems to be found more frequently in the 3' region of the *FLCN* gene, especially after exon 9, in Japanese patients with BHDS (23/30, 76.7%). Both exon 12 and 13 seem to be a hot spot in Japanese BHD patients since c.1347_1353dupCCACCCT in exon 12 (9/30 = 30.0%) and c.1533_1536delGATG in exon 13 (3/30 = 10.0%) are the mutations most frequently detected. On the other hand, exon 11 is a hot spot and represents 50.0% (51/102) of the BHD families in the NCI group. The majority of mutations in exon 11 occurred within the mononucleotide tract of eight cytosine residues, 1278dupC or 1278delC, in the NCI group. However, only two patients (2/30, 6.7%) in the current group had mutations in exon 11, while only one patient with 1278dupC was identified.

DISCUSSION

This study demonstrated, for the first time, that not only a small nucleotide alteration but also a large genomic deletion in the *FLCN* gene causes BHDS. All of the previously reported *FLCN* mutations have been identified with direct sequencing of

Mutation report

Figure 2 Southern blot analysis of the *FLCN* gene. Genomic DNA from two patients (JBR14 and JBR18) and two normal controls (N1 and N2) was digested with either *Bam*HI or *Eco*RI and Southern blotting was performed using ³²P-labelled *hBHD* cDNA probe²⁵ (panel A). Size marker (Mr) was shown on the right. Distribution of 14 exons of the *FLCN* gene, restriction sites of *Bam*HI and *Eco*RI, and expected length of fragment are schematically presented (panel B). The location of an undetermined restriction site which is involved in the generation of an aberrant band is indicated by a dotted arrow. Aberrant bands (a, b, c, d, and e) expected to be generated with a large genomic deletion (a thick shaded line) in JBR14 and JBR18 are depicted with the addition of a dotted line.



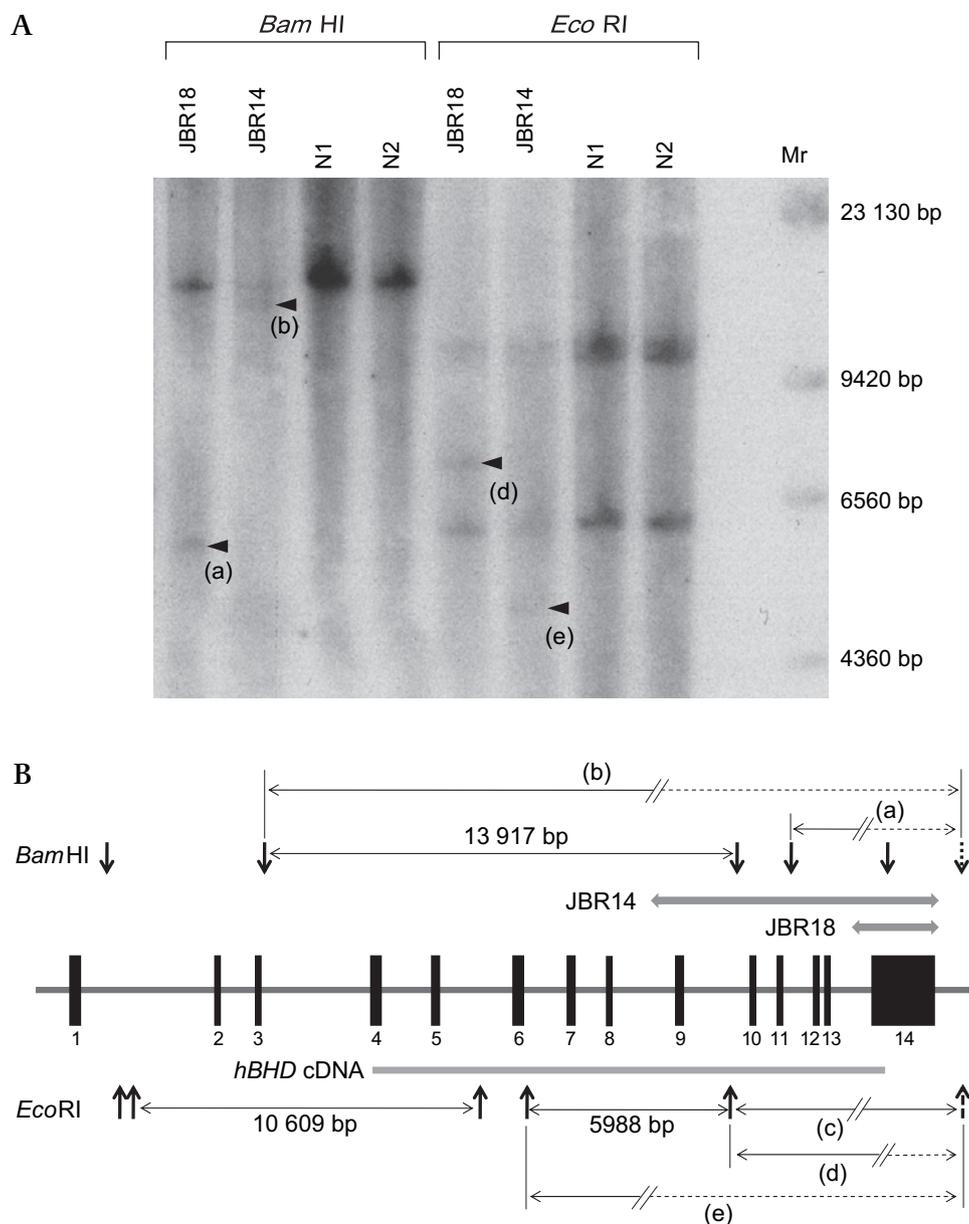

each exon of the *FLCN* gene. Recently, an *FLCN* mutation database has been introduced: <http://shingenetdatabase.com/>.²¹ However, no large genomic deletion in the *FLCN* gene has yet been found in this online database. However, the current study has clearly shown that genetic testing for BHDS should include methods to detect a germline deletion in the *FLCN* gene.

qPCR has recently evolved as a valuable alternative to Southern blotting to demonstrate a genomic deletion and has successfully been applied for a genetic testing of Von-Hippel-Lindau disease,^{13 22} familial hypercholesterolaemia,¹⁴ and long QT syndrome.¹⁶ qPCR analysis of the *FLCN* gene will hereafter become one of the methods to be incorporated into genetic testing for BHDS as well. Other techniques for the detection of copy number changes or large deletions include the multiplex ligation dependent probe amplification (MLPA) method consisting of ligation of oligonucleotide probes having identical end sequences and subsequent multiplex PCR amplification using only one primer pair.²³ MLPA has been successfully applied for the detection of large genomic deletion in LDL receptor gene,¹⁴ the *PROSI* gene in protein S deficiency,¹⁵ and

the *KCNQ1* and *KCNH2* genes in long QT syndrome.¹⁶ Since the MLPA kit for the *FLCN* gene has recently become commercially available, it may therefore be an alternative for qPCR especially if a large number of samples are required to be screened.¹⁴

The Japanese patients in the present hospital based study appear to have a distinct spectrum of *FLCN* mutations in comparison to that of Caucasian patients with BHDS. *FLCN* mutations seem to frequently occur in the 3'-end of the *FLCN* gene in the Japanese. The 3'-end of the *FLCN* gene seems to have a significant relevance with *FLCN* function. Baba *et al* identified the *FLCN* interacting protein, FNIP1, which binds to the C-terminal region of *FLCN*.²⁴ Takagi *et al*²⁵ and Hasumi *et al*²⁶ identified FNIP-L/FNIP2, another *FLCN* interacting protein with homology to FNIP1, and reported that the FNIP-L/FNIP2-binding domain is also present in the C-terminal region of *FLCN*. Germline *FLCN* mutations in the Japanese may directly impair the interaction between *FLCN* and its binding proteins and result in their disease phenotype.

The common mutation between the NCI group and the current study is only the mutation of a cytosine insertion in the

Table 2 Clinical data of the 30 subjects who carry pathogenic *FLCN* mutation

Patient*	Sex	Age†	No. and location of PTX episodes‡	Skin lesion¶	Renal disease	Family history of PTX	Family history of skin lesion	Family history of renal disease	Medical history**	Smoking history
JBR1(B1)	F	23(30)	L(1) R(1)	None	None	Yes	No	No	Endometriosis, PCOS, ovarian cyst, lipoma	Never
JBR2(B2)	F	16(38)	L(3) R(3)	None	None	Yes	No	No	Myoma of the uterus,	Ex-smoker 2.2 pack-years
JBR3(B3)	F	25(40)	L(3)R(2)	None	None	Yes	No	Yes	None	Never
JBR4	F	49(80)	R1	None	None	No	No	No	None	Never
JBR5(B6)	F	35(37)	L(1)R(1)	None	None	Yes	No	No	Myoma of the uterus	Never
JBR6(B7)	F	28(38)	L(2)R(1)	None	None	Yes	No	Yes	Vocal cord nodules, myoma of the uterus, carcinoma of the thyroid gland	Ex-smoker 0.6 pack-years
JBR7	F	52(53)	L(3)	None	None	Yes	No	No	Breast carcinoma	Never
JBR8	M	33(33)	R(1)	None	None	No	No	No	Non-functioning adenoma of adrenal gland	Never
JBR9	F	(31)	Never (lung cyst)	None	None	No	No	No	None	Never
JBR10	F	78(85)	L(1)R(1)	None	None	No	No	No	Colon cancer	Never
JBR11	M	35(38)	R(2)	Nose	None	Yes	No	No	None	Never
JBR12	F	57(68)	L(1)R(2)	Face, neck	Hydronephrosis (L)	No	No	No	Endometriosis	Never
JBR13	F	27(32)	L(2)R(2)	None	None	Yes	Yes	No	None	Never
JBR14	F	27(31)	L(1)R(6)	None	None	No	No	No	None	Never
JBR15	F	38(43)	L(1)R(2)	None	AML(R)	No	No	No	None	Ex-smoker 2.7 pack-years
JBR16	F	26(54)	L(4)	FFs	None	Yes	Yes	No	None	Never
JBR17	M	34(34)	L(5)R(2)	None	None	No	No	No	None	Ex-smoker 18.8 pack-years
JBR18	F	16(46)	L(4)R(4)	None	None	Yes	No	No	None	Never
JBR19	F	unknown(53)	no details (2)	None	Cancer	Yes	No	No	None	Never
JBR20	F	26(38)	L(2)R(2)	None	None	No	No	No	None	Ex-smoker 7.5 pack-years
JBR21	F	20(34)	L(1)R(3)	Chest	None	Yes	No	No	Endometriosis	Never
JBR22	F	41(59)	R(1)	Face, neck	None	Yes	No	No	None	Never
JBR23§	M	25(40)	L(1)R(2)	None	None	Yes	No	No	None	Never
JBR24	F	52(52)	L(1)	None	None	No	No	No	None	Never
JBR25	M	29(32)	L(1)R(3)	None	None	Yes	No	No	None	Never
JBR26	F	21(23)	L(2)R(2)	None	None	No	No	No	None	Never
JBR27	F	65(66)	R(2)	None	None	Yes	No	No	None	Never
JBR28	F	24(44)	L(2)R(1)	None	None	Yes	No	No	None	Never
JBR29	F	51(53)	L(1)R(1)	Neck	None	Yes	Yes	No	None	Ex-smoker 4.7 pack-years
JBR30	M	29(66)	L(3)R(3)	Seborrhoeic keratosis	None	Yes	No	No	Gallbladder polyp	Never

JBR16 had FFs on the nose and JBR30 had seborrhoeic keratosis on the face and the neck.

Family history was obtained by an interview with the patient. *FLCN* mutation status of the family member was undetermined since they did not wish the genetic testing.

*The description in parentheses indicates the correspondence of the patient whose clinical data were already reported in the previous study.¹⁰

†Age (years) at the first PTX is shown. Age at the enrolment in this study is indicated in parenthesis.

‡The number of pneumothorax episode in parentheses.

§The detailed clinical pictures of this case are described elsewhere.¹⁸

¶The locations of skin papules observed are indicated if the patient has no skin biopsy.

**Only medical histories considered to be relevant for BHDS are listed.

FFs, fibrofolliculomas; L, left sided; PCOS, polycystic ovarian syndrome; PTX, pneumothorax; R, right sided.

C₈ tract of exon 11. Accordingly, not only the distribution of mutations but also the nucleotide alterations are different between Caucasians and Japanese. One possible explanation for the apparent difference in the *FLCN* mutations may be due to the difference in an enrolment of the patients between the two groups. NCI group enrolled primarily patients who had some skin lesions or some renal tumours while the current study enrolled patients with multiple lung cysts with or without pneumothorax. In this context, the mutations detected in the

present study may be predisposed to the lung phenotype of BHDS, although no phenotype–genotype correlation has been found so far.^{19,20} Another possibility may be the racial difference between Caucasians and Japanese since some of the inherited tumour suppressor gene syndromes are reported to show racial differences in mutations or clinical manifestations—for example, *APC* gene mutations causing familial adenomatous polyposis^{27,28} and *BRCA1/BRCA2* gene mutations seen in African Americans and Caucasians.^{29,30}

Mutation report

Figure 3 Comparison of *FLCN* germline mutation spectrum reported by the National Cancer Institute (NCI) group and the current study group. The upper half shows the result of NCI group^{19 20} while the lower half is the result of the current study (combined with the previously reported result¹⁰ and the present study). Symbols: red, single nucleotide substitution; blue, deletion and/or insertion; green, splice site mutation; the bars on the bottom, genomic deletion; a star, one patient.



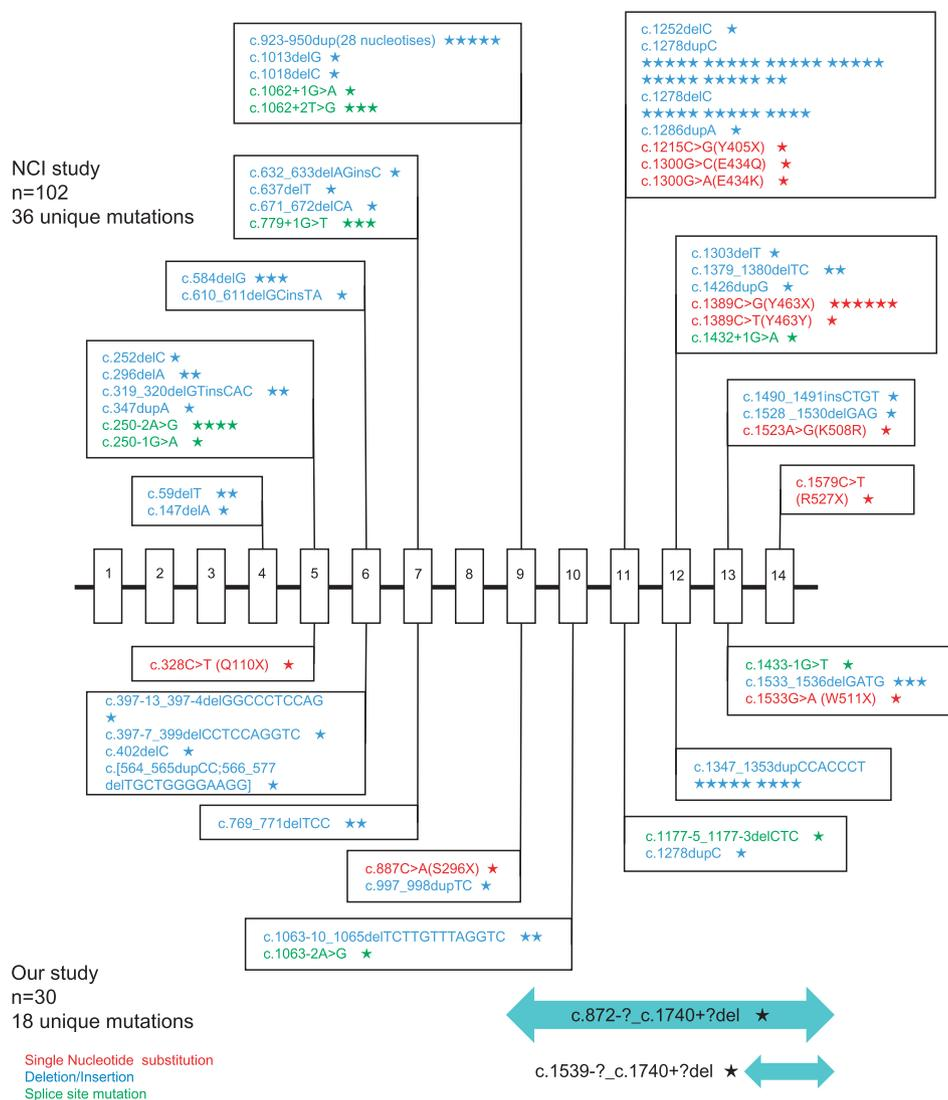

The most frequent combination of phenotypes in the present study group was lung cysts without skin lesions and renal diseases, and was demonstrated in 21 patients (70.0%). All of the patients had multiple lung cysts, and all but one patient had a history of pneumothorax. Although various nucleotide alterations were found in the *FLCN* gene including a germline deletion, no apparent correlation between the BHD phenotype, even in the lung phenotype, and genotype was found. Interestingly, two patients with a germline deletion had pneumothorax repeatedly and showed the highest number of occurrences of pneumothorax in the study population; JBR14 had seven pneumothorax episodes and JBR18 had eight. Further accumulation of patients with a germline deletion is required to determine if it confers the severe lung phenotype.

Toro *et al*²⁰ and Schmidt *et al*¹⁹ in NCI group reported that they found 33 patients (32.4%) with three manifestations (skin lesion, renal tumour, lung cysts/pneumothorax), but there were no patients with three lesions in the present population. In their study population, lung cysts were found on chest CT imaging in 80.4% (82/102) of families and 66.0% (144/218) of individuals with BHDS, respectively. A history of spontaneous pneumothorax was demonstrated in 49.0% (50/102) of families and 34.1% (98/287) of individuals with BHDS, respectively. Although lung cysts/pneumothorax is frequently demonstrated in the NCI group, they had no patient with BHDS whose phenotype is

limited to the lung. As in the findings of the spectrum of germline *FLCN* mutations, the differences in phenotype may also result from the method of enrolment of subjects into the study. Alternatively, racial difference or age at the time of enrolment into the study may be involved. Age related development of phenotype was reported in BHDS. Skin papules are reported to develop after the age of 30 years,¹ while patients with renal tumours increase after the age of 40, although pneumothorax frequently occurs in patients younger than 40 years.⁶ More than half of the patients (16/30; 53.3%) in the current population were more than 40 years old and the majority (29/30; 96.7%) were more than 30 years old, respectively, at the time of enrolment into this study. More patients with the skin and renal phenotype should have been included, but the current population must be carefully followed to determine if they develop any skin and renal disease in the future.

The radiological features of pulmonary cysts that can help to differentiate BHDS from other cystic lung diseases have been identified on chest CT images.³¹ Accordingly, pulmonologists should be aware of BHDS, especially if patients have a family history of pneumothorax and characteristic cysts on chest CT images irrespective of the skin and renal diseases. Genetic testing, including qPCR of the *FLCN* gene, should therefore be performed in order to make an earlier diagnosis of BHDS while, in addition, subsequent care for the future development of renal tumours may also be warranted.

Acknowledgements We would like to thank the physicians listed in the supplementary file for referring patients to us.

Funding Grant-in-Aid for Scientific Research No. 18659242 (Seyama K) and in part by the High Technology Research Center Grant from the Ministry of Education, Culture, Sports, Science, and Technology, Japan.

Competing interests None.

Ethics approval This study was conducted with the approval of the Juntendo University.

Patient consent Obtained.

Provenance and peer review Not commissioned; externally peer reviewed.

REFERENCES

1. **Birt AR**, Hogg GR, Dube WJ. Hereditary multiple fibrofolliculomas with trichodiscomas and acrochordons. *Arch Dermatol* 1977;**113**:1674–7.
2. **Vincent A**, Farley M, Chan E, *et al*. Birt-Hogg-Dube syndrome: a review of the literature and the differential diagnosis of firm facial papules. *J Am Acad Dermatol* 2003;**49**:698–705.
3. **Roth JS**, Rabinowitz AD, Benson M, *et al*. Bilateral renal cell carcinoma in the Birt-Hogg-Dube syndrome. *J Am Acad Dermatol* 1993;**29**:1055–6.
4. **Toro JR**, Glenn G, Duray P, *et al*. Birt-Hogg-Dube syndrome: a novel marker of kidney neoplasia. *Arch Dermatol* 1999;**135**:1195–202.
5. **Binet O**, Audefray D, Beltzer-Garely E, *et al*. [Haber's syndrome. First French family (2 cases)]. *Ann Dermatol Venerol* 1986;**113**:43–50.
6. **Zbar B**, Alvord WG, Glenn G, *et al*. Risk of renal and colonic neoplasms and spontaneous pneumothorax in the Birt-Hogg-Dube syndrome. *Cancer Epidemiol Biomarkers Prev* 2002;**11**:393–400.
7. **Nickerson ML**, Warren MB, Toro JR, *et al*. Mutations in a novel gene lead to kidney tumors, lung wall defects, and benign tumors of the hair follicle in patients with the Birt-Hogg-Dube syndrome. *Cancer Cell* 2002;**2**:157–64.
8. **Vocke CD**, Yang Y, Pavlovich CP, *et al*. High frequency of somatic frameshift BHD gene mutations in Birt-Hogg-Dube-associated renal tumors. *J Natl Cancer Inst* 2005;**97**:931–5.
9. **Graham RB**, Nolasco M, Peterlin B, *et al*. Nonsense mutations in folliculin presenting as isolated familial spontaneous pneumothorax in adults. *Am J Respir Crit Care Med* 2005;**172**:39–44.
10. **Gunji Y**, Akiyoshi T, Sato T, *et al*. Mutations of the Birt Hogg Dube gene in patients with multiple lung cysts and recurrent pneumothorax. *J Med Genet* 2007;**44**:588–93.
11. **Painter JN**, Tapanainen H, Somer M, *et al*. A 4-bp deletion in the Birt-Hogg-Dube gene (FLCN) causes dominantly inherited spontaneous pneumothorax. *Am J Hum Genet* 2005;**76**:522–7.
12. **Bessis D**, Giraud S, Richard S. A novel familial germline mutation in the initiator codon of the BHD gene in a patient with Birt-Hogg-Dube syndrome. *Br J Dermatol* 2006;**155**:1067–9.
13. **Hoebebeck J**, van der Lijft R, Poppe B, *et al*. Rapid detection of VHL exon deletions using real-time quantitative PCR. *Lab Invest* 2005;**85**:24–33.
14. **Damgaard D**, Nissen PH, Jensen LG, *et al*. Detection of large deletions in the LDL receptor gene with quantitative PCR methods. *BMC Med Genet* 2005;**6**:15.
15. **Johansson AM**, Hillarp A, Sall T, *et al*. Large deletions of the PROS1 gene in a large fraction of mutation-negative patients with protein S deficiency. *Thromb Haemost* 2005;**94**:951–7.
16. **Eddy CA**, McCormick JM, Chung SK, *et al*. Identification of large gene deletions and duplications in KCNQ1 and KCNH2 in patients with long QT syndrome. *Heart Rhythm* 2008;**5**:1275–81.
17. **den Dunnen JT**, Antonarakis SE. Mutation nomenclature extensions and suggestions to describe complex mutations: a discussion. *Hum Mutat* 2000;**15**:7–12.
18. **Ishii H**, Oka H, Amemiya Y, *et al*. A Japanese family with multiple lung cysts and recurrent pneumothorax: a possibility of Birt-Hogg-Dubé syndrome. *Int Med* 2009;**48**:1413–7.
19. **Schmidt LS**, Nickerson ML, Warren MB, *et al*. Germline BHD-mutation spectrum and phenotype analysis of a large cohort of families with Birt-Hogg-Dube syndrome. *Am J Hum Genet* 2005;**76**:1023–33.
20. **Toro JR**, Wei MH, Glenn GM, *et al*. BHD mutations, clinical and molecular genetic investigations of Birt-Hogg-Dube syndrome: a new series of 50 families and a review of published reports. *J Med Genet* 2008;**45**:321–31.
21. **Wei MH**, Blake PW, Shevchenko J, *et al*. The folliculin mutation database: an online database of mutations associated with Birt-Hogg-Dube syndrome. *Hum Mutat* 2009;**30**:E880–90.
22. **Hattori K**, Teranishi J, Stolle C, *et al*. Detection of germline deletions using real-time quantitative polymerase chain reaction in Japanese patients with von Hippel-Lindau disease. *Cancer Sci* 2006;**97**:400–5.
23. **Schouten JP**, McElgunn CJ, Waaijer R, *et al*. Relative quantification of 40 nucleic acid sequences by multiplex ligation-dependent probe amplification. *Nucleic Acids Res* 2002;**30**:e57.
24. **Baba M**, Hong SB, Sharma N, *et al*. Folliculin encoded by the BHD gene interacts with a binding protein, FNIP1, and AMPK, and is involved in AMPK and mTOR signaling. *Proc Natl Acad Sci U S A* 2006;**103**:15552–7.
25. **Takagi Y**, Kobayashi T, Shiono M, *et al*. Interaction of folliculin (Birt-Hogg-Dube gene product) with a novel Fnip1-like (Fnip1/Fnlp2) protein. *Oncogene* 2008;**27**:5339–47.
26. **Hasumi H**, Baba M, Hong SB, *et al*. Identification and characterization of a novel folliculin-interacting protein FNIP2. *Gene* 2008;**415**:60–7.
27. **Plawski A**, Slomski R. APC gene mutations causing familial adenomatous polyposis in Polish patients. *J Appl Genet* 2008;**49**:407–14.
28. **Gavert N**, Yaron Y, Naiman T, *et al*. Molecular analysis of the APC gene in 71 Israeli families: 17 novel mutations. *Hum Mutat* 2002;**19**:664.
29. **Pal T**, Perlmuth-Wey J, Holtje T, *et al*. BRCA1 and BRCA2 mutations in a study of African American breast cancer patients. *Cancer Epidemiol Biomarkers Prev* 2004;**13** (11 Pt 1):1794–9.
30. **Shen D**, Wu Y, Subbarao M, *et al*. Mutation analysis of BRCA1 gene in African-American patients with breast cancer. *J Natl Med Assoc* 2000;**92**:29–35.
31. **Tobino K**, Gunji Y, Kurihara M, *et al*. Characteristics of pulmonary cysts in Birt-Hogg-Dubé syndrome: Thin-section CT findings of the chest in 12 patients. *Eur J Radiol* 2009 Sep 24. [Epub ahead of print].